THE MALE BRAIN



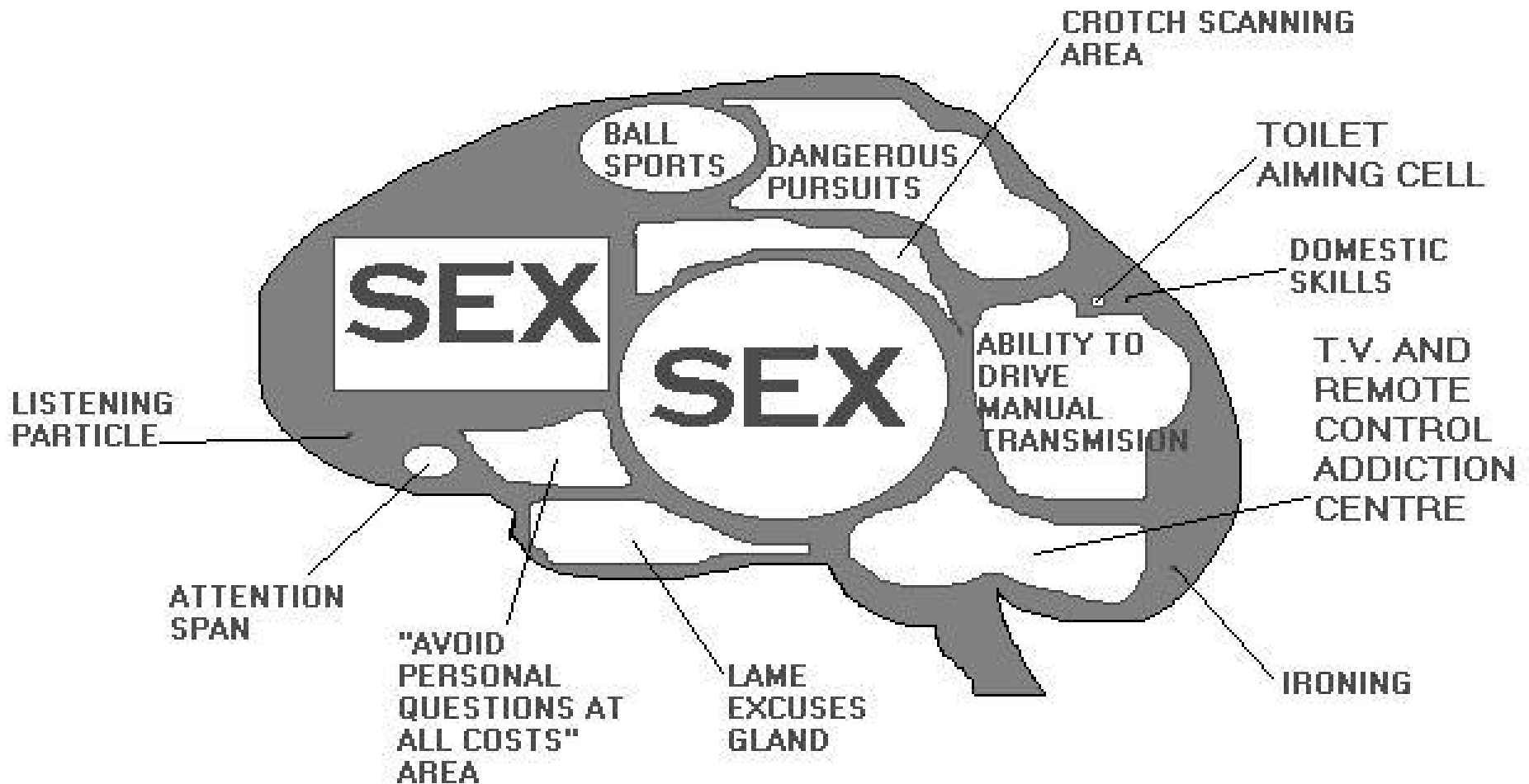

FOOTNOTE: the "Listening to children cry in the middle of the night" gland is not shown due to its small and underdeveloped nature. Best viewed under a microscope.

FEMALE BRAIN



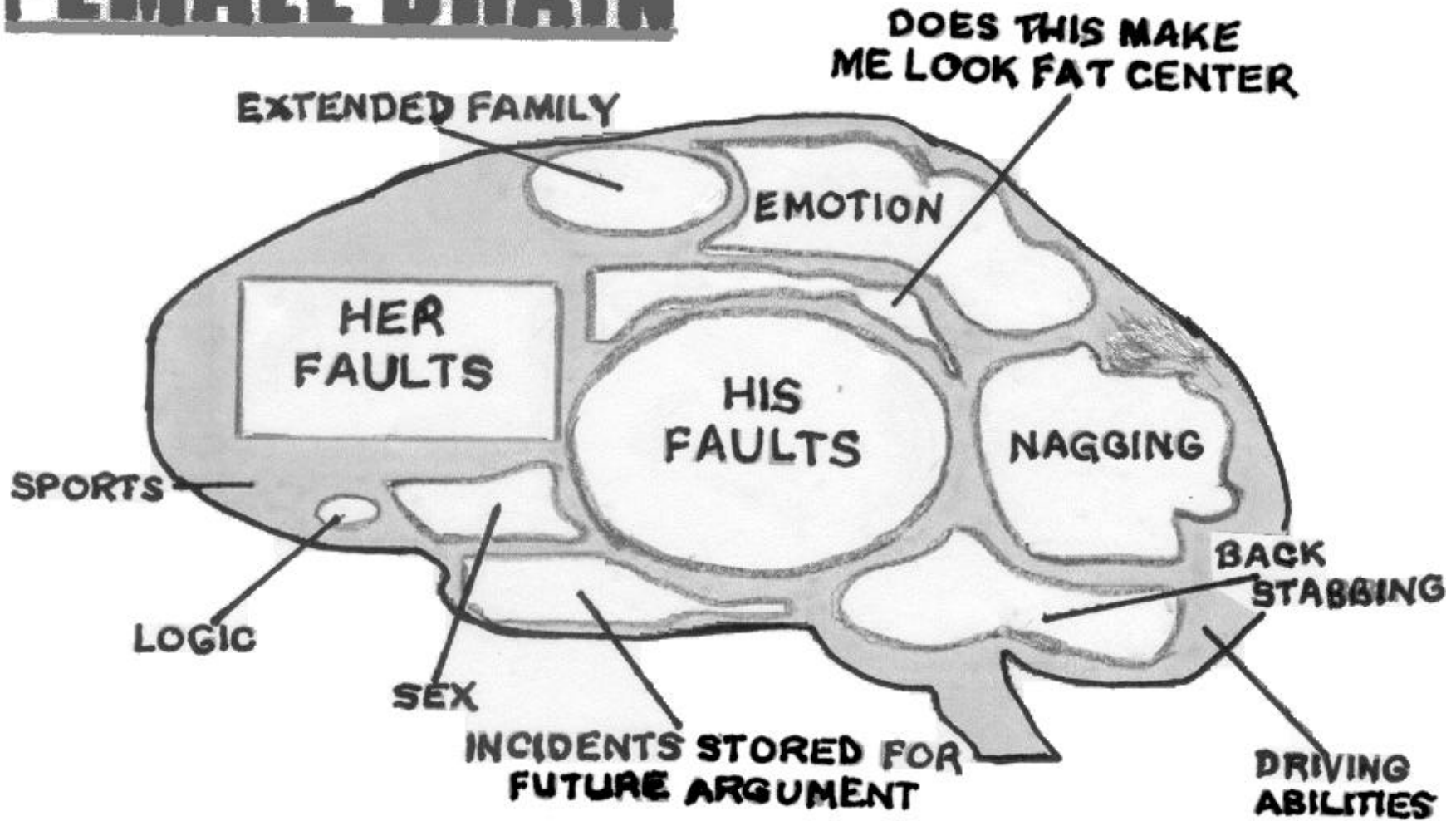

The female brain as depicted by 7 male nurses.

© 2004 R. Alfaro-LeFevre. All rights reserved. www.AlfaroTeachSmarter.com